



Caption: Fot. 16. Prawidłowy obraz nerki królika w badaniu ultrasonograficznym.

Description:

Dimensions: 600 x 469

aperture: 0

credit:

camera:

caption:

created\_timestamp: 0

copyright:

focal\_length: 0

iso: 0

shutter\_speed: 0



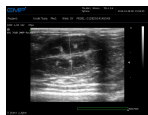

title:

orientation: 1

keywords: Array