

Caption: Fot. 6b. Okno kostne - badanie jam nosowych psa z przewlekłym wyciekaniem z nozdrzy.

Description:

Dimensions: 1440 x 900

aperture: 0

credit:

camera:

caption:

created_timestamp: 0

copyright:

focal_length: 0

iso: 0

shutter_speed: 0

title:



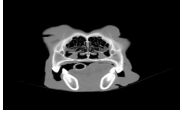

orientation: 1
keywords: Array